



1. 骨科隊成員在醫院正門合照  
Orthopaedic team 2. 併指 Syndactyly  
3, 4 手術後病人 Postoperative patients  
5, 6 手術室工作情況 Working in the  
operating room 7, 8 雙足外翻患者  
Bilateral foot valgus deformity

# 天鄰/房角石青海骨科隊

## Qinghai Orthopaedic Team



青海省西寧市福利慈善醫院 Charity Hospital, Xining, Qinghai Province  
June 11 to 17, 2017







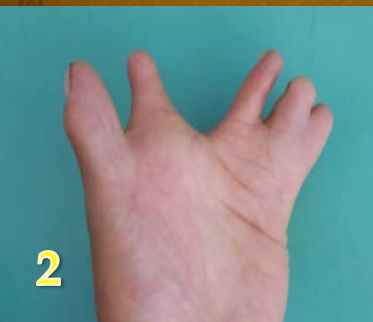

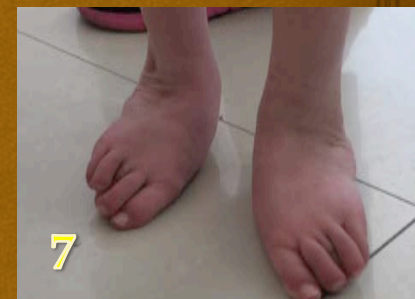

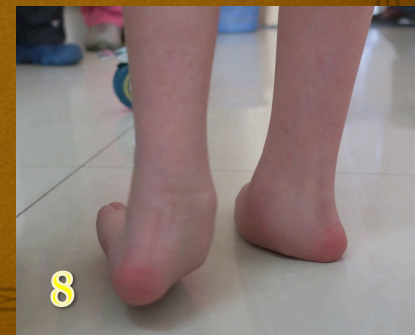

# 天鄰/房角石青海整型外科隊

## Plastic Surgery Team

hisfound@aol.com



www.his-foundation.org

天鄰小檔案 HIS File

整型外科隊員 Plastic team members 13

骨科隊員 Orthopaedic team members 7

整型外科病人 Plastic patients 18

骨科病人 Orthopaedic patients 5

1, 2, 3 手術室留影 Pictures in operating room

4 道別會與病人合照 Photos with patients and family at farewell

5, 6 病人手術前後照片 Preoperative and postoperative photos

