

## 我們的病人 *Our Patients*



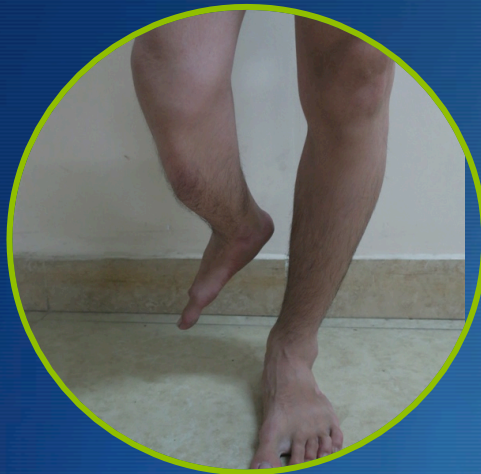

先天性右小腿異常 Congenital anomaly of right leg



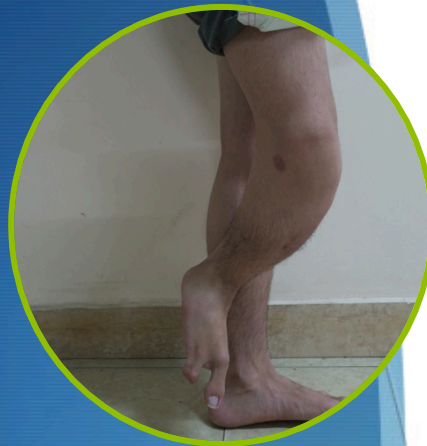

多生的大姆指  
Duplicated thumb



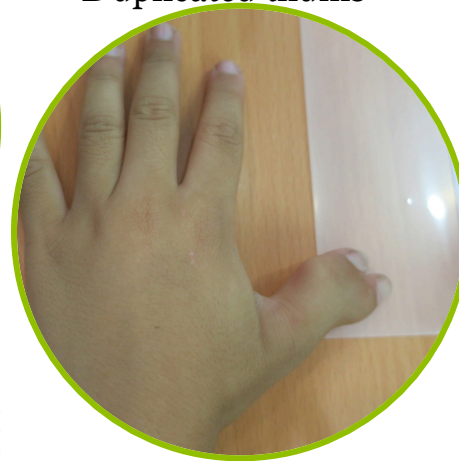

大腿肌肉因為藥物注射而纖維化，  
引致左膝前翻及馬蹄足 Left knee  
recurvatum and left foot equinus as  
a result of quadriceps fibrosis due  
to intramuscular injection

右下肢先天性羊膜帶及雙腳  
先天性截指 Congenital  
amniotic band right leg and  
bilateral toe amputation

左足被蛇咬後變形  
成馬蹄足 Left  
Equinus deformity  
as a result of snake  
bite



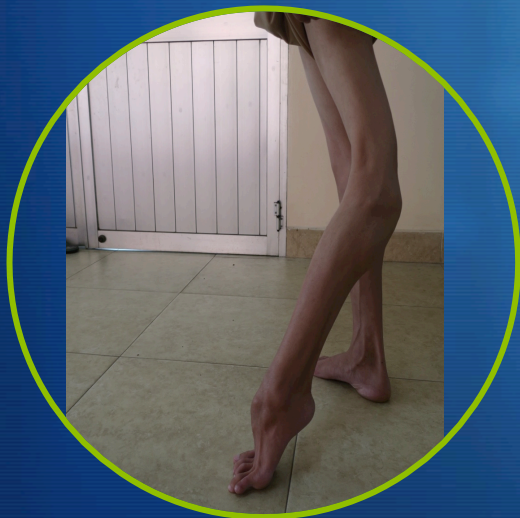

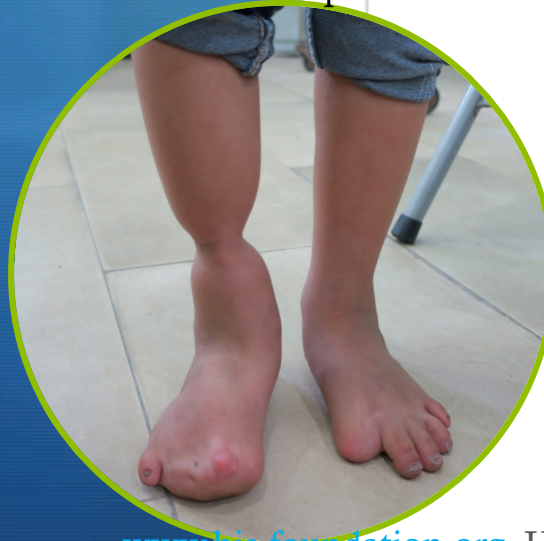

先天性雙前臂異常  
Congenital clubhands



## Vietnam Orthopedic Mission



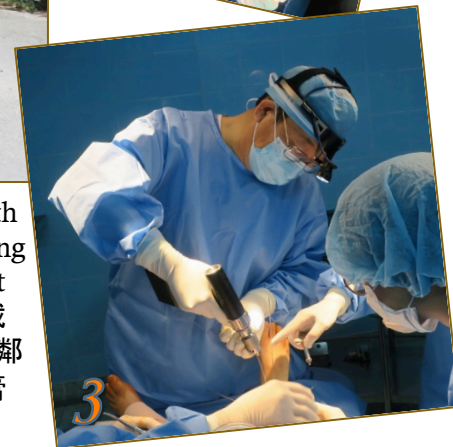

(1) 天鄰骨科隊與醫院工作人員在醫院正門合照 HIS volunteers had photo with the hospital workers at the main entrance of hospital (2) 進行腰麻 administering spinal anesthesia (3) 在手術中 performing surgery (4) 病人在道別會中 Patient at farewell (5) 手術後的患者 Postoperative patient (6) 物理治療師在教患者截肢後之運動 Physical therapist was teaching stump exercises to amputee (7) 天鄰義工與病人及家屬合照 Volunteers, patients, and family members (8) 處理石膏 cast management (9) 天鄰義工與本地醫護人員合照 Picture of HIS volunteers and local health workers

