



## 越南醫療短宣隊

## Vietnam Medical Mission

(1) 骨科隊隊員合照 Team photograph (2,3) 門診 Out-patient clinic (4,5) 斜頸手術前後比較 Before & after torticollis surgery (6) 雙側偏平足 Bilateral flat foot (7) 右馬蹄足 right equinus deformity (8,9,10) 左足馬蹄內翻及手術後照片 Left clubfoot before and after surgery



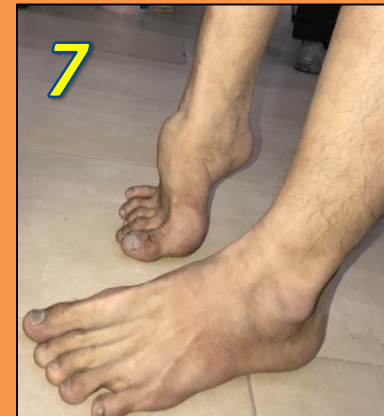

6 -12/01/2019





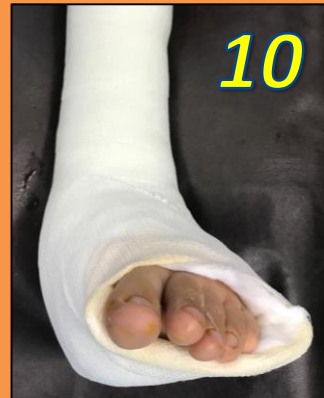

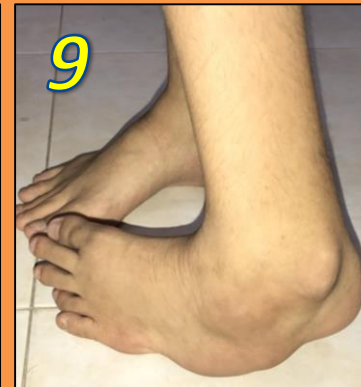

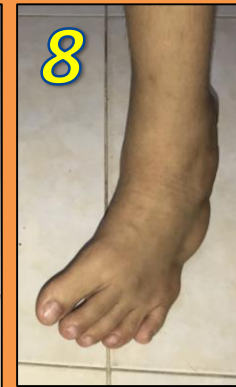

# 越南醫療短宣隊 Vietnam Medical Mission



4



5

1,2,3,7 手術室工作情況 Working in the operation room  
4,8. 與病人合照 Picture with patients  
5,6 物理治療 Physiotherapy  
9 與韓國宣教士合照 Picture with Korean missionaries



6



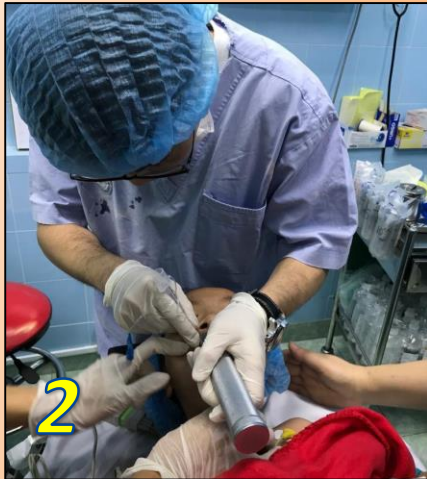

2



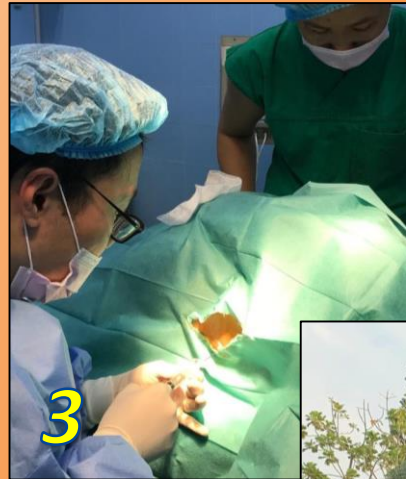

3

## 天鄰小檔案 HIS File

天鄰隊員 Team members 14  
手術病人 Surgery patients 12  
物理治療病人 Physiotherapy 11  
手術 Operations 19  
支具 Braces 6



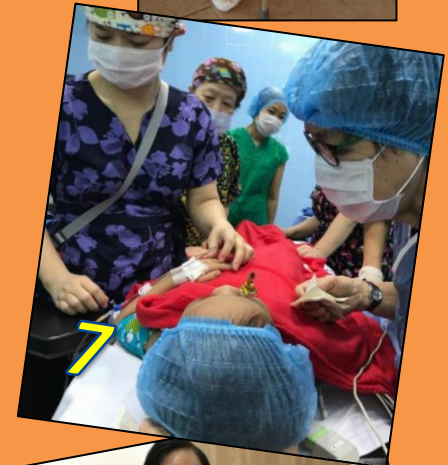

7



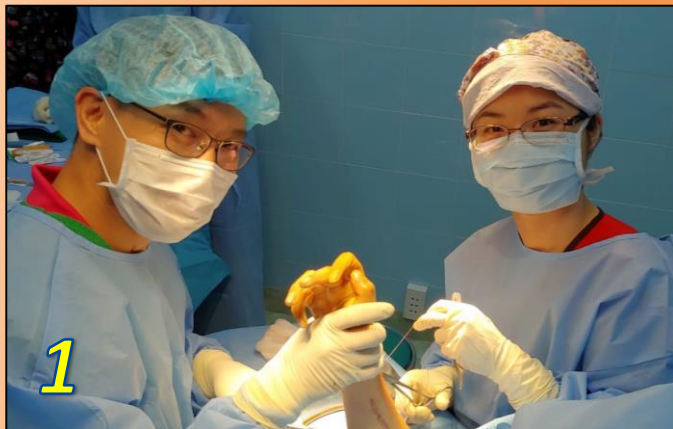

1



9



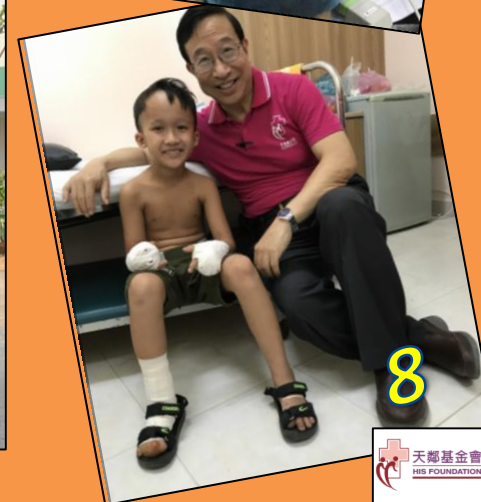

8