



雙側馬蹄內翻
Bilateral clubfoot

右小腿內旋
Internal tibial
torsion right side.



Kurdistan Medical Team
庫爾德斯坦醫療隊

13/2 to 5/3/2022



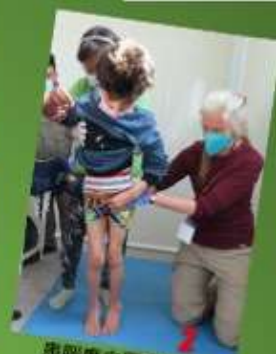

患腦癱之男童
Boy with cerebral palsy

- 1 醫療隊員在醫院大樓外合照 Team photo outside the main hospital building.
- 2,7,8 手術病人 Patients for surgery.
- 3 一位母親帶著病孩等候診治 A mother and her sick child waiting for consultation.
- 4,5,6 難民營剪映 Photos of refugee camp.



6



5



www.his-foundation.org
HISFound@aol.com



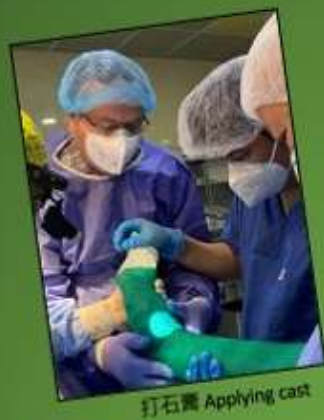

打石膏 Applying cast



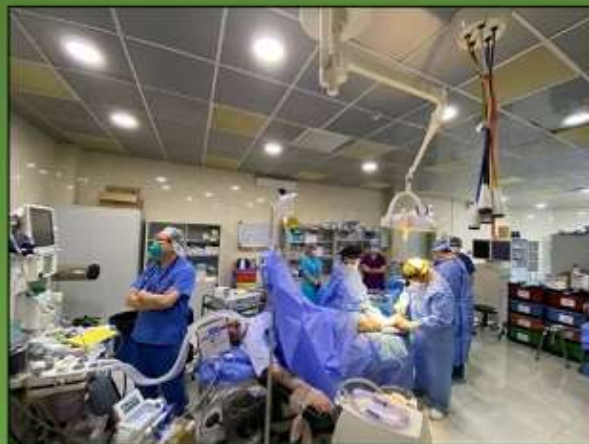

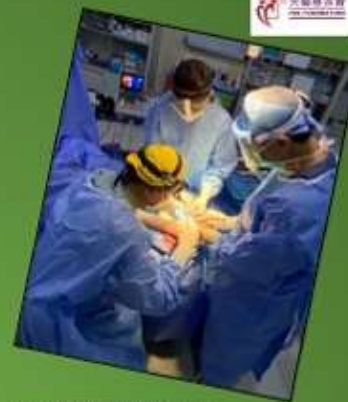

www.his-foundation.org
HISFound@aol.com



在臨時診所為病人檢查
Examining patient in a
temporary clinic.

骨科隊檔案 Orthopedic Team

Information:
門診病人 Outpatients 140
手術病人 Surgery patients 25
物理治療 Physical therapy 42
支具 Braces 47

**流動醫療隊資料 Mobile
Medical Unit Information:**
探訪家庭 Families visited 20
病人 Patients 45



病人手術後出院
Patients discharged
after surgeries.

